

# Apexogenesis, Apexification

Or revascularization

Patient 9 years old had injury 7 months earlier . Tooth 11 was broken and tooth filling was placed . After 2 months , the fistula appeared in the root plan. The dentist has prescribed an antybiotic orally. When the patient came to our office, she complained about the pain of this tooth.



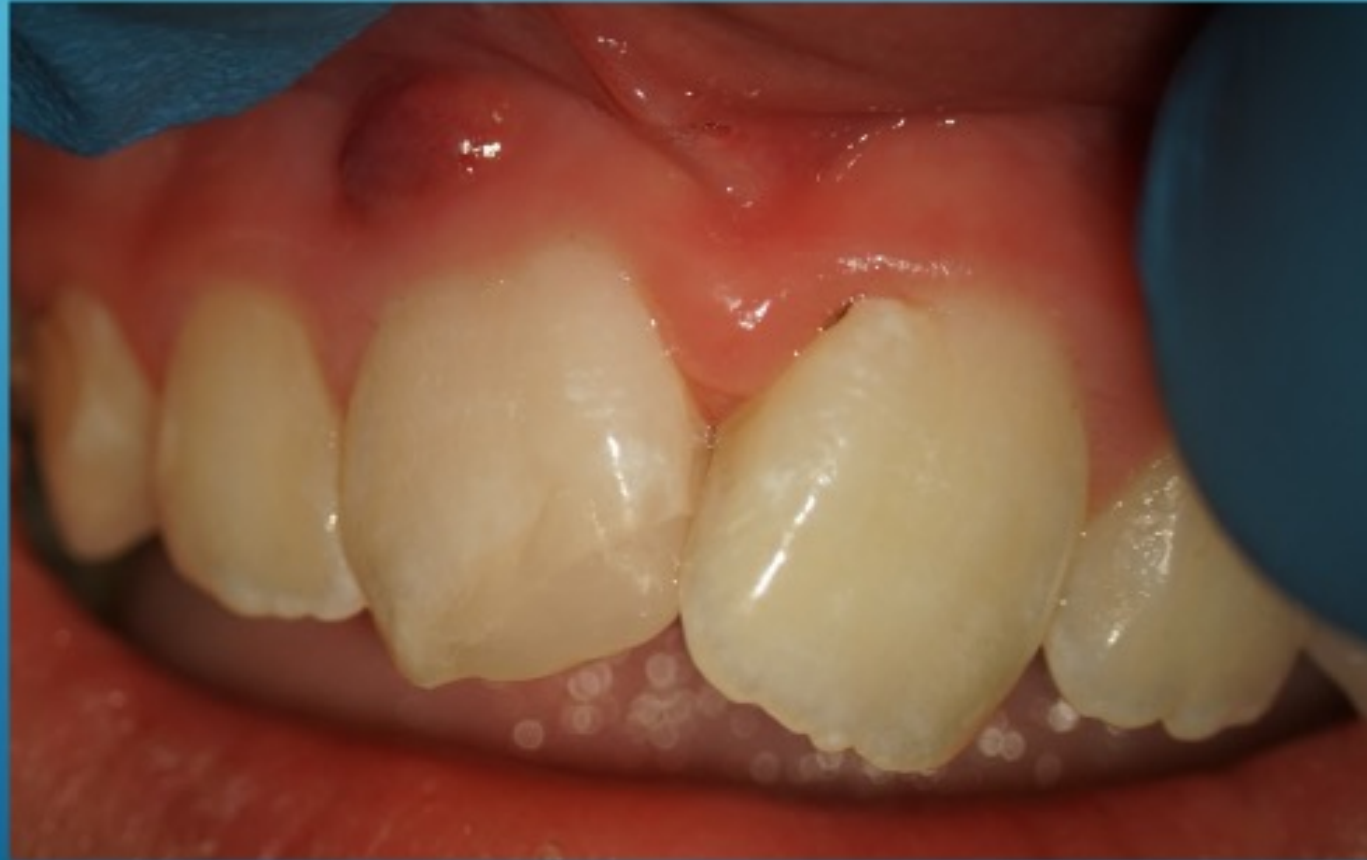

10.08.2017



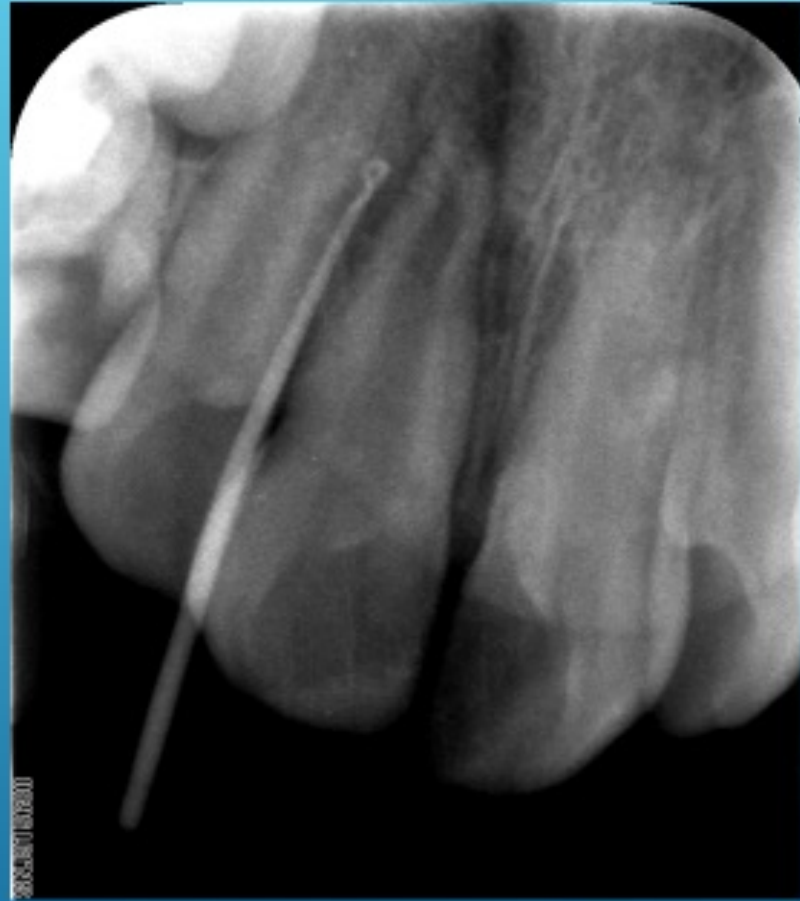

The X ray with the gutta percha point

Stimulation of bleeding and coagulum with the vital tissue in the canal has been done. Apical third was sealed with MTA.



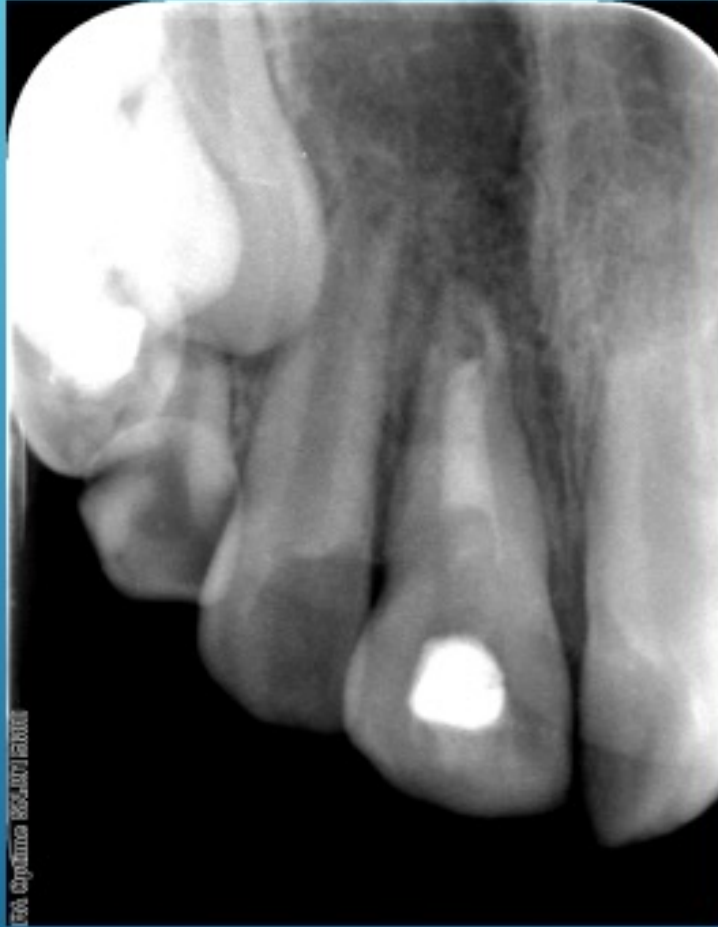

07.09.2017

## Healing of apical root



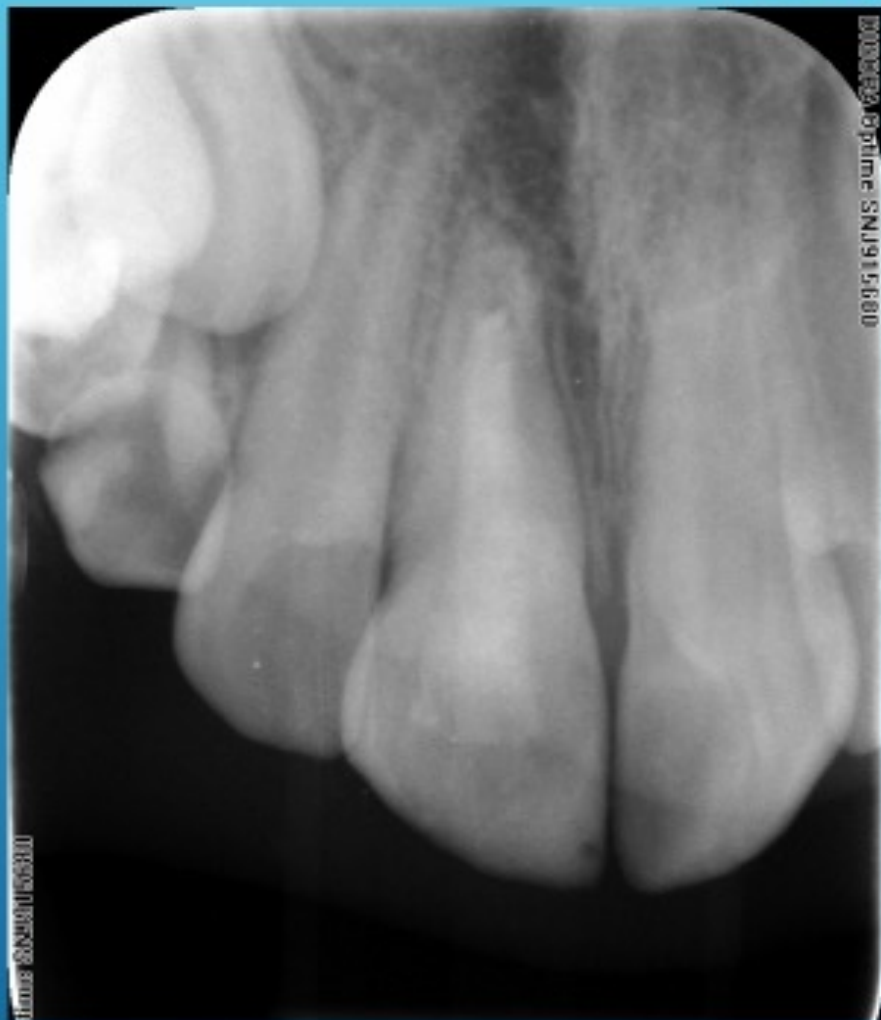

4 months follow up



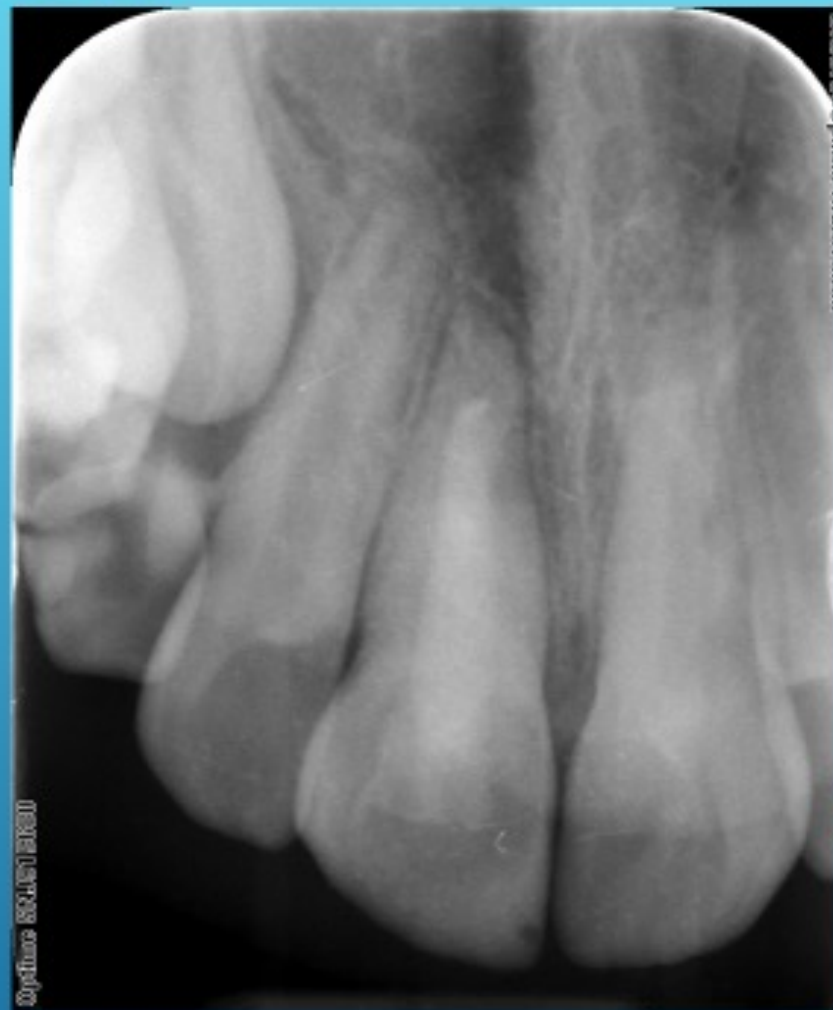

7 months follow up